JoÅ;ko Bezić

List of Publications by Year in descending order

Source: https://exaly.com/author-pdf/8246527/publications.pdf Version: 2024-02-01

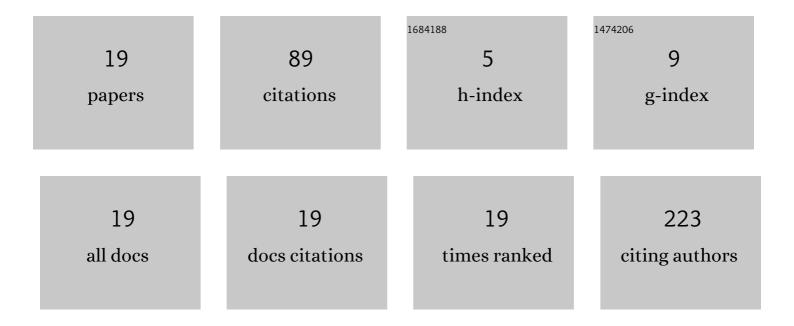

ΙοΔικο Βετιάτ

#	Article	IF	CITATIONS
1	SARS-CoV-2 Antibody Seroprevalence in Industry Workers in Split-Dalmatia and Åibenik-Knin County, Croatia. Journal of Occupational and Environmental Medicine, 2021, 63, 32-37.	1.7	24
2	Salivary Oncocytic Cystadenoma with Intraluminal Crystalloids: a Case Report with Review of the Literature. Head and Neck Pathology, 2011, 5, 419-422.	2.6	15
3	Immunohistochemically Detected High Expression of Matrix Metalloproteinase-2 as Predictor of Poor Prognosis in Duke's B Colon Cancer. Croatian Medical Journal, 2008, 49, 636-642.	0.7	9
4	Osteonevus of Nanta Revisited: Clinicopathological Features of 33 Cases. American Journal of Dermatopathology, 2016, 38, 859-861.	0.6	7
5	HER-2/neu Assessment for Gastric Carcinoma: Validation of Scoring System. Hepato-Gastroenterology, 2012, 59, 300-3.	0.5	6
6	Mammographic screening has failed to improve pathohistological characteristics of breast cancers in Split region of Croatia. Breast Disease, 2013, 34, 47-51.	0.8	5
7	Minimal Breast Cancer in Split Region of Croatia on the Eve of the National Mammographic Screening Program. Breast Journal, 2009, 15, 429-431.	1.0	4
8	Intraductal fibroadenoma and intraductal phyllodes tumour—a part of the spectrum of the breast ductal adenoma?. Virchows Archiv Fur Pathologische Anatomie Und Physiologie Und Fur Klinische Medizin, 2010, 456, 105-106.	2.8	4
9	Breast fibroadenoma with pseudoangiomatous (PASH-like) stroma. Breast Disease, 2018, 37, 155-157.	0.8	4
10	Near-Diploid Hyperploidy in Early Breast Cancer (T1a,b) is Associated with Higher Risk of Lymph Node Involvement. Pathology and Oncology Research, 2013, 19, 71-77.	1.9	3
11	Flow cytometric DNA hypertetraploidy tends to be more frequent in male than in female breast cancers. Virchows Archiv Fur Pathologische Anatomie Und Physiologie Und Fur Klinische Medizin, 2015, 466, 185-189.	2.8	2
12	A 52-year-old woman with a subcutaneous, slightly movable and painless nodule in the left breast. Annals of Saudi Medicine, 2006, 26, 403-404.	1.1	2
13	Clinicopathological Characteristics of BRAF V600E Mutated Melanomas in the Dalmatian Region of Croatia. Acta Dermatovenerologica Croatica, 2019, 27, 225-230.	0.1	2
14	Signet ring lobular carcinoma in situ as a part of the "rosen triad" (tubular carcinoma,) Tj ETQq0	0 0 rgBT /	Overlock 10 T
15	DIAGNOSIS: Subcutaneous breast nodule due to <i>Dirofilaria repens</i> infestation. Annals of Saudi Medicine, 2006, 26, 414-416.	1.1	1
16	Fibroadenoma with "immature-like―type of usual ductal hyperplasia. Breast Disease, 2016, 36, 157-160.	0.8	0
17	Pseudocystic Nevus. International Journal of Surgical Pathology, 2020, 28, 643-644.	0.8	0
18	Invasive breast carcinoma with hyaline globules ("thanatosomesâ€). Breast Disease, 2020, 39, 43-45.	0.8	0

#	Article	IF	CITATIONS
19	Building the COVID-19 Testing Capacities in Croatia: Establishing the Interdepartmental COVID-19 Unit at the Split University Hospital Centre. Acta Clinica Croatica, 2021, 60, 254-258.	0.2	Ο