Karthik Shyam

List of Publications by Year in descending order

Source: https://exaly.com/author-pdf/7659408/publications.pdf Version: 2024-02-01

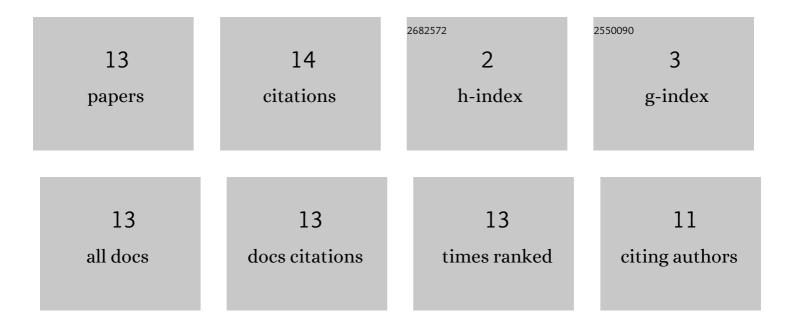

Κλατμικ ζηνλω

#	Article	IF	CITATIONS
1	Utilizing CT soft-tissue markers as a screening tool for acute invasive fungal sinusitis. British Journal of Radiology, 2022, 95, 20210749.	2.2	1
2	Peek screw displacement after PCL reconstruction: A radiographic red herring solved by MRI. Journal of Radiology Case Reports, 2022, 16, 10-16.	0.4	1
3	Adult with infected spontaneous perinephric urinoma secondary to uro-obstruction by VUJ calculus: â€~pop-off' mechanism. BMJ Case Reports, 2021, 14, e240390.	0.5	0
4	A 2-year-old child with dorsal dermal sinus presenting with sudden onset of inability to stand. BMJ Case Reports, 2021, 14, e239284.	0.5	0
5	Elderly male patient with gastrocolic fistula following severe acute necrotising pancreatitis. BMJ Case Reports, 2021, 14, e240426.	0.5	2
6	Middle-aged patient with haematochezia and anaemia presenting with rectal GIST. BMJ Case Reports, 2021, 14, e240872.	0.5	0
7	Assessment of interobserver reliability and predictive values of CT semiquantitative and severity scores in COVID lung disease. Egyptian Journal of Radiology and Nuclear Medicine, 2021, 52, .	0.6	2
8	Progressively growing paediatric knee swelling: synovial haemangioma. BMJ Case Reports, 2021, 14, e242694.	0.5	2
9	Child with Wyburn-Mason syndrome presenting with sudden onset of intracranial haemorrhage. BMJ Case Reports, 2020, 13, e237145.	0.5	1
10	Microscopic polyangiitis presenting with bilateral spontaneous perinephric haematoma. BMJ Case Reports, 2020, 13, e239282.	0.5	1
11	Multimodality imaging in a patient with hydatid disease of the pelvic bone. BMJ Case Reports, 2020, 13, e237830.	0.5	1
12	Elderly male patient with unilateral proptosis and decreased vision of the left eye. BMJ Case Reports, 2020, 13, e239285.	0.5	1
13	Ultrasound findings in a patient with tuberculous epididymo-orchits. BMJ Case Reports, 2020, 13, e237832.	0.5	2