Ado Danazumi Geidam

List of Publications by Year in descending order

Source: https://exaly.com/author-pdf/7219872/publications.pdf Version: 2024-02-01

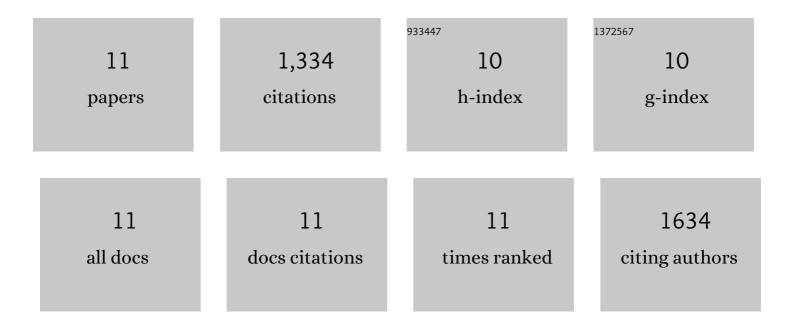

#	Article	IF	CITATIONS
1	Effect of early tranexamic acid administration on mortality, hysterectomy, and other morbidities in women with post-partum haemorrhage (WOMAN): an international, randomised, double-blind, placebo-controlled trial. Lancet, The, 2017, 389, 2105-2116.	13.7	974
2	When getting there is not enough: a nationwide crossâ€sectional study of 998 maternal deaths and 1451 nearâ€misses in public tertiary hospitals in a lowâ€income country. BJOG: an International Journal of Obstetrics and Gynaecology, 2016, 123, 928-938.	2.3	152
3	Rising trend and indications of caesarean section at the university of Maiduguri teaching hospital, Nigeria. Annals of African Medicine, 2009, 8, 127.	0.5	40
4	Trends in maternal mortality in a tertiary institution in Northern Nigeria. Annals of African Medicine, 2009, 8, 221.	0.5	40
5	A 5-year review of maternal mortality associated with eclampsia in a tertiary institution in northern Nigeria. Annals of African Medicine, 2009, 8, 81.	0.5	27
6	Child labor and sexual assault among girls in Maiduguri, Nigeria. International Journal of Gynecology and Obstetrics, 2009, 104, 64-67.	2.3	26
7	Polygamy and the use of contraceptives. International Journal of Gynecology and Obstetrics, 2008, 101, 88-92.	2.3	23
8	Prevalence, risk factors and effects of placental malaria in the UMTH, Maiduguri, North-eastern, Nigeria: A cross-sectional study. Journal of Obstetrics and Gynaecology, 2009, 29, 307-310.	0.9	20
9	Pregnancy outcome among grand multiparous women at the University of Maiduguri Teaching Hospital: A case control study. Journal of Obstetrics and Gynaecology, 2011, 31, 404-408.	0.9	20
10	Outcome of twin deliveries at the University of Maiduguri Teaching Hospital: A 5-year review. Nigerian Journal of Clinical Practice, 2011, 14, 345.	0.6	12
11	A huge abdomino-pelvis tumour in a prepubertal girl: A case report of dysgerminoma infiltrating both ovaries and uterus in an 11-year-old girl in Maiduguri. Annals of African Medical Research, 2020, 3, .	0.1	0