Lawrence M Roth

List of Publications by Year in descending order

Source: https://exaly.com/author-pdf/5047499/publications.pdf Version: 2024-02-01

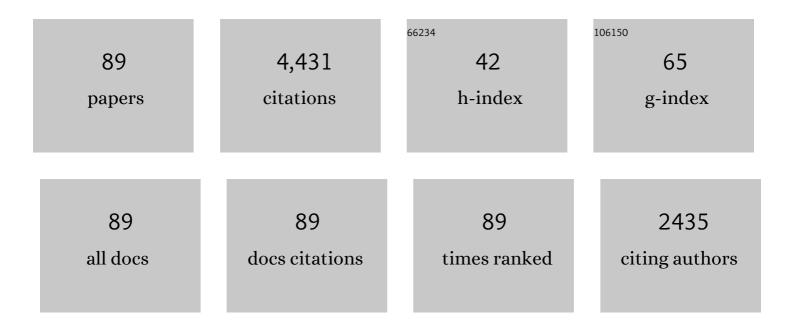

#	Article	IF	CITATIONS
1	Germline and somatic SMARCA4 mutations characterize small cell carcinoma of the ovary, hypercalcemic type. Nature Genetics, 2014, 46, 438-443.	9.4	383
2	Secondary ovarian neoplasia. A clinicopathologic study of 35 cases. Cancer, 1984, 53, 1164-1174.	2.0	172
3	Malignant Struma Ovarii: An Analysis of 88 Cases, Including 27 With Extraovarian Spread. International Journal of Gynecological Pathology, 2009, 28, 405-422.	0.9	160
4	The enigma of struma ovarii. Pathology, 2007, 39, 139-146.	0.3	155
5	Large Cell Calcifying Sertoli Cell Tumor of the Testis. American Journal of Surgical Pathology, 1997, 21, 1271-1280.	2.1	151
6	Sertoli-leydig cell tumors: A clinicopathologic study of 34 cases. Cancer, 1981, 48, 187-197.	2.0	150
7	OCT4. American Journal of Surgical Pathology, 2004, 28, 1341-1346.	2.1	141
8	Brenner tumors but not transitional cell carcinomas of the ovary show urothelial differentiation: immunohistochemical staining of urothelial markers, including cytokeratins and uroplakins. Virchows Archiv Fur Pathologische Anatomie Und Physiologie Und Fur Klinische Medizin, 2001, 438, 181-191.	1.4	108
9	Extramammary pacet's disease of the vulva:A clinicopathologic study of 13 cases. Cancer, 1977, 39, 2540-2549.	2.0	105
10	Typical Thyroid-Type Carcinoma Arising in Struma Ovarii: A Report of 4 Cases and Review of the Literature. International Journal of Gynecological Pathology, 2008, 27, 496-506.	0.9	101
11	Cotyledonoid Dissecting Leiomyoma of the Uterus. American Journal of Surgical Pathology, 1996, 20, 1455-1461.	2.1	98
12	Recent Advances in the Pathology and Classification of Ovarian Germ Cell Tumors. International Journal of Gynecological Pathology, 2006, 25, 305-320.	0.9	93
13	Ovarian brenner tumors. I. Metaplastic, proliferating, and of low malignant potential. Cancer, 1985, 56, 582-591.	2.0	88
14	Inhibin immunohistochemistry applied to ovarian neoplasms: A novel, effective, diagnostic tool. Human Pathology, 1997, 28, 1247-1254.	1.1	86
15	Invasive and noninvasive implants in ovarian serous tumors of low malignant potential. Cancer, 1986, 57, 1240-1247.	2.0	85
16	Recent Advances in the Pathology and Classification of Ovarian Sex Cord-Stromal Tumors. International Journal of Gynecological Pathology, 2006, 25, 199-215.	0.9	85
17	<i>KIT</i> gene mutation and amplification in dysgerminoma of the ovary. Cancer, 2011, 117, 2096-2103.	2.0	85
18	Ovarian endometrioid tumors mimicking sertoli and sertoli-leydig cell tumors. Sertoliform variant of endometrioid carcinoma. Cancer, 1982, 50, 1322-1331.	2.0	82

#	Article	IF	CITATIONS
19	Gonadal and extragonadal yolk sac carcinomas. A clinicopathologic study of 14 cases. Cancer, 1976, 37, 812-820.	2.0	81
20	Ovarian clear cell adenofibromatous tumors. Benign, of low malignant potential, and associated with invasive clear cell carcinoma. Cancer, 1984, 53, 1156-1163.	2.0	77
21	Chromosome 12p abnormalities in dysgerminoma of the ovary: a FISH analysis. Modern Pathology, 2006, 19, 611-615.	2.9	75
22	Proliferating Brenner tumors. Cancer, 1971, 27, 687-693.	2.0	73
23	Highly Differentiated Follicular Carcinoma Arising From Struma Ovarii. International Journal of Gynecological Pathology, 2008, PAP, 213-22.	0.9	70
24	Ovarian stromal tumors containing leydig cells.II. Pure leydig cell tumor, non-hilar type. Cancer, 1973, 32, 952-960.	2.0	68
25	Expression of CD117 (c-kit) receptor in dysgerminoma of the ovary: diagnostic and therapeutic implications. Modern Pathology, 2005, 18, 1411-1416.	2.9	68
26	Sex Cord–Stromal Tumors of the Testis With Entrapped Germ Cells. American Journal of Surgical Pathology, 2000, 24, 535-542.	2.1	65
27	Ovarian stromal tumors containing leydig cells.I. Stromal-leydig cell tumor and non-neoplastic transformation of ovarian stroma to leydig cells. Cancer, 1973, 32, 940-951.	2.0	63
28	Inclusions of non-neoplastic thyroid tissue within cervical lymph nodes. Cancer, 1965, 18, 105-111.	2.0	59
29	Müllerian adenosarcoma of the uterine cervix with heterologous elements.A light and electron microscopic study. Cancer, 1976, 37, 1725-1736.	2.0	59
30	Epithelioid sarcoma of the vulva. Evidence suggesting a more aggressive behavior than extra-genital epithelioid sarcoma. Cancer, 1983, 52, 1462-1469.	2.0	59
31	Ovarian brenner tumors. II. Malignant. Cancer, 1985, 56, 592-601.	2.0	58
32	Ovarian metastases from cervical carcinomas other than pure adenocarcinomas. A report of 12 cases. Cancer, 1993, 71, 407-418.	2.0	57
33	Lymphomatoid granulomatosis.A clinicopathologic study of four cases. Cancer, 1976, 38, 846-853.	2.0	55
34	Perspectives on testicular germ cell neoplasms. Human Pathology, 2017, 59, 10-25.	1.1	55
35	The brenner tumor.A clinicopathologic study of 57 cases. Cancer, 1971, 27, 332-342.	2.0	54
36	Recent Advances in the Pathology and Classification of Gonadal Neoplasms Composed of Germ Cells and Sex Cord Derivatives. International Journal of Gynecological Pathology, 2007, 26, 313-321.	0.9	53

#	Article	IF	CITATIONS
37	Ovarian Yolk Sac Tumors in Older Women Arising From Epithelial Ovarian Tumors or With No Detectable Epithelial Component. International Journal of Gynecological Pathology, 2011, 30, 442-451.	0.9	53
38	Loss of SMARCA4 (BRG1) protein expression as determined by immunohistochemistry in small ell carcinoma of the ovary, hypercalcaemic type distinguishes these tumours from their mimics. Histopathology, 2016, 69, 727-738.	1.6	52
39	Juvenile granulosa cell tumor.A clinicopathologic study of three cases with ultrastructural observations. Cancer, 1979, 44, 2194-2205.	2.0	49
40	Ovarian endometrioid adenofibromatous and cystadenofibromatous tumors: Benign, proliferating, and malignant. Cancer, 1981, 48, 1838-1845.	2.0	47
41	Morphologic, immunohistochemical, and fluorescence in situ hybridization study of ovarian embryonal carcinoma with comparison to solid variant of yolk sac tumor and immature teratoma. Human Pathology, 2010, 41, 716-723.	1.1	47
42	Bowenoid dysplasia of the vulva. Cancer, 1982, 50, 2910-2919.	2.0	44
43	Clear-cell adenocarcinoma of the female genital tract.A light and electron microscopic study. Cancer, 1974, 33, 990-1001.	2.0	41
44	Malignant oncocytoma of the parotid gland. A light and electron microscopic study. Cancer, 1976, 37, 1607-1614.	2.0	40
45	Carcinoid islet cell tumor of the duodenum and associated multiple carcinoid tumors of the ileum.An electron microscopic study. Cancer, 1971, 27, 910-918.	2.0	39
46	Retiform differentiation in ovarian sertoli-leydig cell tumors. A clinicopathologic study of six cases from a gynecologic oncology group study. Cancer, 1985, 55, 1093-1098.	2.0	38
47	Ovarian mucinous cystadenocarcinoma with mural nodule of carcinomatous derivation a light and electron microscopic study. Cancer, 1983, 51, 141-148.	2.0	35
48	Ovarian Strumal Carcinoid: An Immunocytochemical and Ultrastructural Study of Two Cases. American Journal of Clinical Pathology, 1982, 77, 622-631.	0.4	32
49	Partly luteinized theca cell tumor of the ovary. Cancer, 1983, 51, 1697-1704.	2.0	32
50	Fine structure of the brenner tumor. Cancer, 1971, 27, 1482-1488.	2.0	29
51	Perspectives on testicular sex cord–stromal tumors and those composed of both germ cells and sex cord–stromal derivatives with a comparison to corresponding ovarian neoplasms. Human Pathology, 2017, 65, 1-14.	1.1	24
52	Ovarian Myxoma: Ultrastructural and Immunohistochemical Findings. Ultrastructural Pathology, 1992, 16, 429-438.	0.4	23
53	Perspectives on Pure Ovarian Stromal Neoplasms and Tumor-like Proliferations of the Ovarian Stroma. American Journal of Surgical Pathology, 2011, 35, e15-e33.	2.1	21
54	Sebaceous Carcinoma of the Eyelid with Pagetoid Involvement of the Bulbar and Palpebral Conjunctiva. Journal of Cutaneous Pathology, 1977, 4, 134-145.	0.7	20

#	Article	IF	CITATIONS
55	Mitotically active cellular luteinized thecoma of the ovary and luteinized thecomatosis associated with sclerosing peritonitis: Case studies, comparison, and review of the literature. Pathology Research and Practice, 2010, 206, 744-748.	1.0	20
56	Gynandroblastoma with Elements Resembling Juvenile Granulosa Cell Tumor. International Journal of Gynecological Pathology, 1997, 16, 387-391.	0.9	19
57	Classical gonadoblastoma: its relationship to the â€~dissecting' variant and undifferentiated gonadal tissue. Histopathology, 2018, 72, 545-555.	1.6	19
58	Gonadoblastoma: origin and outcome. Human Pathology, 2020, 100, 47-53.	1.1	19
59	The differentiation of carcinomas of teratomatous origin from embryonal carcinoma a light and electron microscopic study. Cancer, 1986, 57, 257-263.	2.0	18
60	Osteosarcoma of the uterine cervix associated with hyperplastic and atypical mesonephric rests. Cancer, 1988, 62, 1594-1600.	2.0	18
61	Signet ring stromal cell tumor revisited and related signet ring cell lesions of the ovary. Human Pathology, 2014, 45, 636-642.	1.1	16
62	Evidence of a dual histogenetic pathway of sacrococcygeal teratomas. Histopathology, 2017, 70, 290-300.	1.6	14
63	Classic and "Dissecting―Gonadoblastoma in a Phenotypic Girl With a 46, XX Peripheral Karyotype and No Evidence of a Disorder of Sex Development. International Journal of Gynecological Pathology, 2019, 38, 581-587.	0.9	13
64	Stromomyoma of the Uterus. Ultrastructural Pathology, 1985, 9, 137-143.	0.4	11
65	The Pathogenesis of Ovarian Myxoma. International Journal of Gynecological Pathology, 2013, 32, 368-378.	0.9	11
66	On the histogenesis of mixed germ cell-sex cord stromal tumour of the gonads. Journal of Clinical Pathology, 2017, 70, 222-227.	1.0	10
67	Variants of Yolk Sac Tumor. , 2005, 10, 186-192.		9
68	Risk factors in thyroidâ€ŧype carcinoma arising in ovarian struma: a report of 15 cases with comparison to ordinary struma ovarii. Histopathology, 2010, 57, 148-152.	1.6	9
69	Perspectives on Signet Ring Stromal Cell Tumor and Related Signet Ring Cell Lesions of the Gonads. Advances in Anatomic Pathology, 2014, 21, 443-449.	2.4	9
70	Whole-Genome and Segmental Homozygosity Confirm Errors in Meiosis as Etiology of Struma Ovarii. Cytogenetic and Genome Research, 2020, 160, 2-10.	0.6	9
71	Mixed germ cell–sex cord stromal tumor of the testis with an intratubular component: a problem in differential diagnosis. Human Pathology, 2016, 51, 51-56.	1.1	8
72	On the Pathogenesis of Sclerosing Stromal Tumor of the Ovary. International Journal of Gynecological Pathology, 2014, 33, 449-462.	0.9	7

#	Article	IF	CITATIONS
73	Expression of Transcription Factors and Nuclear Receptors in Mixed Germ Cell-Sex Cord Stromal Tumor and Related Tumors of the Gonads. International Journal of Gynecological Pathology, 2015, 34, 528-534.	0.9	7
74	On being a pathologist—passing on the torch of knowledge. Human Pathology, 2012, 43, 165-171.	1.1	6
75	Protein expression of the transcription factors DMRT1, TCLF5, and OCT4 in selected germ cell neoplasms of the testis. Human Pathology, 2018, 82, 68-75.	1.1	6
76	Involuting Luteinized Thecoma of the Ovary. International Journal of Gynecological Pathology, 2014, 33, 23-29.	0.9	5
77	Gonadoblastoma versus ovarian mixed germ cell-sex cord stromal tumor in women or girls with no evidence of a disorder of sex development: A problem in differential diagnosis. Pathology Research and Practice, 2020, 216, 153198.	1.0	5
78	Macroscopic Sertoli cell nodule of the testis containing numerous spermatogonia. Pathology Research and Practice, 2016, 212, 943-945.	1.0	4
79	Gonadoblastoma in individuals with a normal karyotype and no evidence of a disorder of sex development. Pathology, 2020, 52, 605-607.	0.3	4
80	History of Gynecological Pathology. International Journal of Gynecological Pathology, 1997, 16, 81-85.	0.9	3
81	Highly differentiated follicular thyroid-type carcinoma of the ovary reconsidered. Journal of Clinical Pathology, 2021, 74, 553-557.	1.0	3
82	Application of Electron Microscopy to Diagnosis in Gynecologic Neoplasms and Tumorlike Conditions. Ultrastructural Pathology, 1985, 9, 131-136.	0.4	2
83	Luteinized thecomatosis and other conditions associated with sclerosing peritonitis: a problem in causation, management, and nomenclature. Expert Review of Anticancer Therapy, 2021, 21, 239-240.	1.1	2
84	Aleksander Talerman, M.D., Ph.D., F.R.C.Path International Journal of Gynecological Pathology, 2013, 32, 246-247.	0.9	1
85	Mixed germ cell-sex cord stromal tumour of the testis and ovary: comparison and contrast. Pathology, 2021, 53, 166-169.	0.3	1
86	Tubular Krukenberg Tumor of the Ovary: An Ultrastructural Study. Ultrastructural Pathology, 1985, 9, 145-150.	0.4	0
87	Evidence supporting the existence of testicular mixed germ cell-sex cord stromal tumor Pathol Res Pract. Pathology Research and Practice, 2021, 217, 153296.	1.0	0
88	On the existence of testicular mixed germ cell-germ cell sex cord-stromal tumor as a distinct entity. Virchows Archiv Fur Pathologische Anatomie Und Physiologie Und Fur Klinische Medizin, 2021, 478, 811-811.	1.4	0
89	Genetic and epigenetic regulation in neoplasms composed of both germ cells and sex cord elements. Pathology Research and Practice, 2021, 222, 153428.	1.0	Ο