Deepanjan Bhattacharya

List of Publications by Year in descending order

Source: https://exaly.com/author-pdf/4705001/publications.pdf Version: 2024-02-01

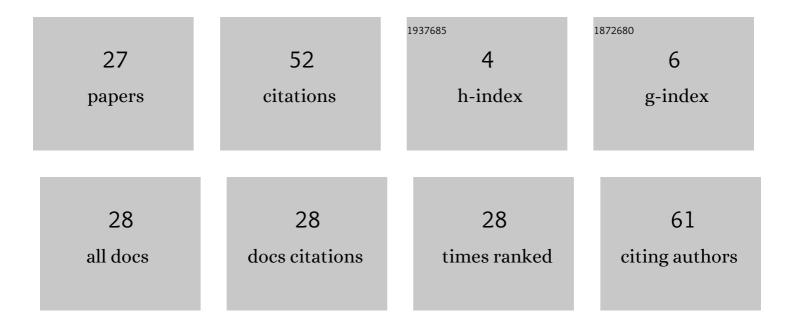

#	Article	IF	CITATIONS
1	â€~Misplaced' central venous catheter in a newborn: Reminder of a common congenital anomaly. Tropical Doctor, 2021, 51, 243-244.	0.5	0
2	Kawasaki disease in siblings in close temporal proximity to each other—what are the implications?. Clinical Rheumatology, 2021, 40, 849-855.	2.2	10
3	Infection triggered anti complement factor H (CFH) positive atypical Hemolytic Uremic Syndrome in children: Âlessons for the clinical nephrologist. Journal of Nephrology, 2021, 34, 943-947.	2.0	1
4	Large Impending Paradoxical Embolus: Thrombotic Railroading from Right Ventricle to Left Ventricular Outflow. Journal of Cardiovascular Imaging, 2021, 29, 284.	0.7	0
5	Cardiac magnetic resonance imaging in right ventricular outflow tract arrhythmia: a retrospective analysis from a tertiary care centre in South India. Acta Cardiologica, 2021, 76, 1-6.	0.9	0
6	Congenital Nephrotic Syndrome and the Heart: Lest We Forget!. Journal of Neonatology, 2021, 35, 169-170.	0.2	0
7	Left ventricular noncompaction in primary systemic carnitine deficiency: A rare association. Annals of Pediatric Cardiology, 2021, 14, 521.	0.5	1
8	Congenital Cytomegalovirus Infection Masquerading as Antenatal Ventriculomegaly With Intraventricular Hemorrhage in a Term Neonate. Neurohospitalist, The, 2020, 10, 55-57.	0.8	1
9	Lurking Infantile Pertussis: Experience from a Tertiary Care Center in Northern India. Journal of Pediatric Infectious Diseases, 2020, 15, 257-261.	0.2	2
10	Overdosage of <i>Calcarea phosphorica</i> causes severe hypocalcaemia in a toddler. Tropical Doctor, 2020, 50, 242-243.	0.5	1
11	Clinical profile of symptomatic congenital cytomegalovirus infection: cases from a tertiary hospital in north India. Tropical Doctor, 2020, 50, 282-284.	0.5	2
12	Pituitary macroadenoma secondary to Hashimoto's thyroiditis: inadvertent diagnosis in a pre-pubertal girl. Tropical Doctor, 2020, 50, 240-242.	0.5	0
13	Extensive spontaneous cerebral haemorrhage after Russell's viper bite. BMJ Case Reports, 2020, 13, e233200.	0.5	1
14	Chylothorax in a child with nephrotic syndrome. Indian Journal of Nephrology, 2020, 30, 32.	0.5	6
15	Corpus callosum agenesis with interhemispheric cyst: a neuroimage to remember. BMJ Case Reports, 2019, 12, e231375.	0.5	3
16	Goldenhar Syndrome with Imperforate Anus: New Association or Coincidence!. Indian Journal of Pediatrics, 2019, 86, 1150-1150.	0.8	0
17	Hepatomegaly with neutropenia: a girl with glycogen storage disease lb. BMJ Case Reports, 2019, 12, e230660.	0.5	1
18	Multiple cerebral sinus venous thrombosis and venous infarct: rare complication of tuberculous meningitis in a child. BMJ Case Reports, 2019, 12, e231419.	0.5	5

#	Article	IF	CITATIONS
19	Haemophagocytic lymphohistiocytosis with pulmonary mucormycosis: fatal association. BMJ Case Reports, 2019, 12, e230587.	0.5	4
20	Bilateral non-tender parotidomegaly: a clue for underlying HIV infection and lymphocytic interstitial pneumonia. BMJ Case Reports, 2019, 12, e229130.	0.5	1
21	Lipomatosis of spinal epidural space, peritoneum, and renal sinus: a rare complication of long-term steroid therapy in a child with nephrotic syndrome. Child's Nervous System, 2019, 35, 1401-1405.	1.1	8
22	Prolonged neonatal hyperbilirubinaemia in a case of congenital hypopituitarism. BMJ Case Reports, 2019, 12, bcr-2018-228793.	0.5	1
23	Chylous ascites during peritoneal dialysisin a toddler: a rare complication. BMJ Case Reports, 2019, 12, e229848.	0.5	1
24	Tear of long head of biceps following cardiopulmonary resuscitation: a rare complication. BMJ Case Reports, 2019, 12, e229218.	0.5	0
25	Spontaneous pneumothorax in an infant: an unusual complication of pertussis. BMJ Case Reports, 2019, 12, e231878.	0.5	0
26	Intraventricular haemorrhage and obstructive hydrocephalus in a term neonate: an uncommon presentation of haemophilia B. BMJ Case Reports, 2018, 2018, bcr-2018-225341.	0.5	1
27	Congenital hypoplasia of depressor anguli oris muscle (CHDAOM): an uncommon cause of asymmetric crying facies in childhood. BMJ Case Reports, 2018, 2018, bcr-2018-227240.	0.5	2