Tessho Maruyama

List of Publications by Year in descending order

Source: https://exaly.com/author-pdf/4250456/publications.pdf Version: 2024-02-01

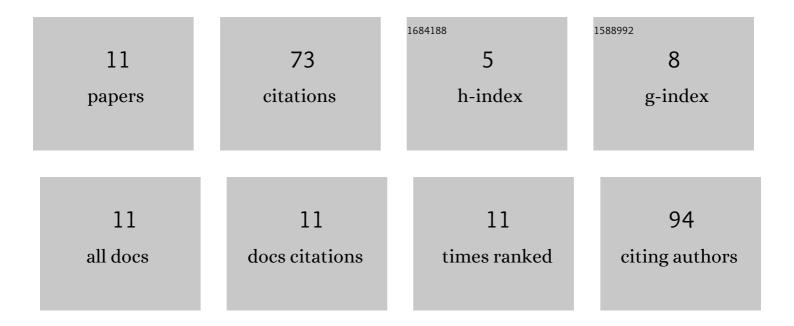

#	Article	IF	CITATIONS
1	Quadruple Multiple Primary Malignancies: Early Detection of Second Primary Malignancy by Esophagogastroduodenoscopy/Colonoscopy Is Crucial for Patients with Classic Kaposi's Sarcoma. Diagnostics, 2020, 10, 218.	2.6	3
2	Dedifferentiated liposarcoma of the oral floor: A case study and literature review of 50Ã ⁻ Â;¼2cases of head and neck neoplasm. Oncology Letters, 2018, 15, 7681-7688.	1.8	9
3	Triple primary cancer of the head and neck, skin and prostate: A case report and literature review. Oncology Letters, 2018, 16, 5249-5256.	1.8	1
4	Triple primary malignancies of surface osteosarcoma of jaw, myelodysplastic syndrome and colorectal cancer as a second primary cancer detected by PET2‑[18F]‑fluoro‑2‑deoxy‑D‑glucose posi emission tomography: A case report. Oncology Letters, 2018, 15, 9901-9907.	itr d8	0
5	A case of dermoid cyst associated with cartilage in the tongue. Nihon Koku Geka Gakkai Zasshi, 2018, 64, 270-273.	0.0	0
6	Indolent growth of low-grade myofibroblastic sarcoma of the cheek mimics benign lesions: A case report and literature review. Oncology Letters, 2017, 13, 4307-4314.	1.8	19
7	Kikuchi-Fujimoto disease in the regional lymph nodes with node metastasis in a patient with tongue cancer: A case report and literature review. Oncology Letters, 2017, 14, 257-263.	1.8	8
8	MicroRNA-196a-5p is a potential prognostic marker of delayed lymph node metastasis in early-stage tongue squamous cell carcinoma. Oncology Letters, 2017, 15, 2349-2363.	1.8	13
9	Successful tongue cancer surgery under general anesthesia in a 99-year-old patient in Okinawa, Japan: A case report and review of the literature. Oncology Letters, 2016, 12, 1675-1678.	1.8	0
10	Impact of metronomic neoadjuvant chemotherapy on early tongue cancer. Cancer Chemotherapy and Pharmacology, 2016, 78, 833-840.	2.3	13
11	Synchronous quadruple multiple primary cancers of the tongue, bilateral breasts, and kidney in a female patient with a disease-free survival time of more than 5Ayears: a case report. World Journal of	1.9	7