Athul S Puthalath

List of Publications by Year in descending order

Source: https://exaly.com/author-pdf/2626012/publications.pdf Version: 2024-02-01

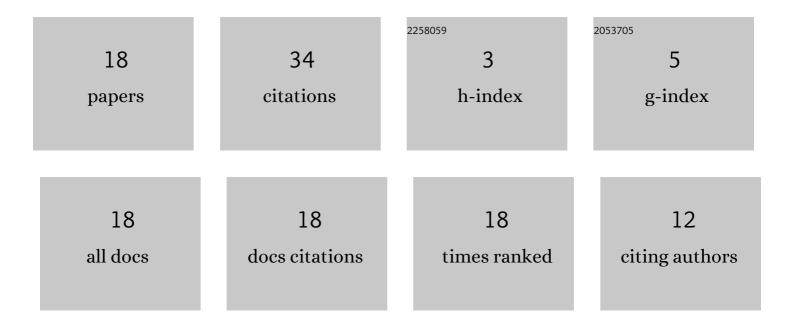

Δτητή ς διιτηλιάτη

#	Article	IF	CITATIONS
1	Pre-eclampsia associated bilateral serous retinal detachment. BMJ Case Reports, 2020, 13, e238358.	0.5	7
2	Cobalt blue light unit filter - A smartphone attachment for blue light photography. Indian Journal of Ophthalmology, 2021, 69, 2841.	1.1	7
3	Case Report: Foveolitis as an Indicator of Underlying Undiagnosed Dengue Fever. American Journal of Tropical Medicine and Hygiene, 2021, 104, 110-114.	1.4	4
4	Alport syndrome with bilateral simultaneous anterior and posterior lenticonus with severe temporal macular thinning. BMJ Case Reports, 2019, 12, e229554.	0.5	3
5	Macular dual retinitis with Herpes simplex and Cytomegalovirus following periocular corticosteroid in a patient of Pemphigus Vulgaris. European Journal of Ophthalmology, 2023, 33, NP82-NP87.	1.3	3
6	A case of Axenfeld-Rieger syndrome (ARS) with asymmetric ocular phenotypes and left glaucomatous optic atrophy. BMJ Case Reports, 2020, 13, e237224.	0.5	2
7	Rapidly reversing bilateral macular edema associated with fluid overload in a young type 1 diabetic. Indian Journal of Ophthalmology, 2019, 67, 1221.	1.1	2
8	An innovative filter for smartphones in tele-ophthalmology. Indian Journal of Medical Research, 2020, 152, 22.	1.0	2
9	Chronic Discharging Sinus of Upper Lid Due to the Missed Wooden Foreign Body. Nepalese Journal of Ophthalmology, 2019, 10, 176-179.	0.2	1
10	Congenital aniridia with ectopia lentis and unilateral buphthalmos: an unusual presentation. BMJ Case Reports, 2021, 14, e244000.	0.5	1
11	Isolated bilateral limbal dermoid, preauricular skin tags and ametropic amblyopia. BMJ Case Reports, 2021, 14, e245078.	0.5	1
12	Orbital floor fracture due to recreational cliff diving - A rare presentation. Indian Journal of Ophthalmology, 2020, 68, 1179.	1.1	1
13	Teaching NeuroImages: Neurocysticercosis With Unilateral Vision Loss. Neurology, 2021, 96, e2035-e2036.	1.1	0
14	A rare case of type 3 usher syndrome with bilateral cystoid macular edema treated with topical dorzolamide. Taiwan Journal of Ophthalmology, 2021, 11, 183.	0.7	0
15	Bilateral multifocal choroidal metastasis as the presenting feature of non-small-cell lung carcinoma. BMJ Case Reports, 2021, 14, e242264.	0.5	0
16	3D: Decreased vision, dizziness, and disc edema. Oman Journal of Ophthalmology, 2020, 13, 176.	0.3	0
17	Optical coherence tomography angiography-guided diagnosis of a traumatic choroidal rupture-associated choroidal neovasular membrane and its management with intravitreal ranibizumab. Taiwan Journal of Ophthalmology, 2021, 11, 300-304.	0.7	0
18	Undiagnosed malignant hypertension presenting as a direct spontaneous carotid-cavernous fistula with complete loss of vision and hyphaema. BMJ Case Reports, 2022, 15, e246243.	0.5	0