List of Publications by Year in descending order

Source: https://exaly.com/author-pdf/2070218/publications.pdf Version: 2024-02-01

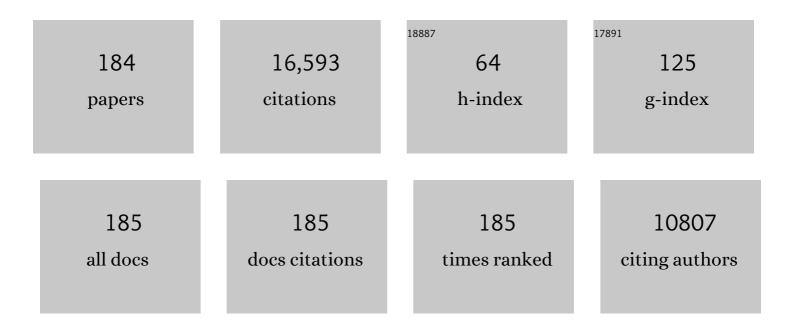

#	Article	IF	CITATIONS
1	Subspecialized radiological reporting reduces radiology report turnaround time. Insights Into Imaging, 2020, 11, 114.	1.6	8
2	Pain reduction after lumbar epidural injections using particulate versus non-particulate steroids: intensity of the baseline pain matters. European Radiology, 2019, 29, 3379-3389.	2.3	10
3	Recovery after unilateral knee replacement due to severe osteoarthritis and progression in the contralateral knee: a randomised clinical trial comparing daily 2000 IU versus 800 IU vitamin D. RMD Open, 2018, 4, e000678.	1.8	17
4	Symptomatic, Magnetic Resonance Imaging–Confirmed Cervical Disk Herniation Patients: A Comparative-Effectiveness Prospective Observational Study of 2 Age- and Sex-Matched Cohorts Treated With Either Imaging-Guided Indirect Cervical Nerve Root Injections or Spinal Manipulative Therapy, Journal of Manipulative and Physiological Therapeutics, 2016, 39, 210-217.	0.4	9
5	MR imaging of healthy knees in varying degrees of flexion using a stretchable coil array provides comparable image quality compared to a standard knee coil array. European Journal of Radiology, 2016, 85, 518-523.	1.2	5
6	Are the presence of MODIC changes on MRI scans related to "improvement―in low back pain patients treated with lumbar facet joint injections?. BMC Musculoskeletal Disorders, 2015, 16, 234.	0.8	16
7	Internal Derangements of Joints—Past, Present, and Future. Investigative Radiology, 2015, 50, 601-614.	3.5	10
8	Is the lateral extension of the acromion related to the outcome of shoulder injections?. European Radiology, 2015, 25, 267-273.	2.3	13
9	Does normalized signal intensity of cervical discs on T2 weighted MRI images change in whiplash patients?. Injury, 2014, 45, 784-791.	0.7	10
10	The evolution of degenerative marrow (Modic) changes in the cervical spine in neck pain patients. European Spine Journal, 2014, 23, 584-589.	1.0	23
11	Are Modic changes related to outcomes in lumbar disc herniation patients treated with imaging-guided lumbar nerve root blocks?. European Journal of Radiology, 2014, 83, 1786-1792.	1.2	22
12	Polling the readers of Skeletal Radiology. Skeletal Radiology, 2014, 43, 1351-1351.	1.2	0
13	The development and implementation of an outcomes database for imaging-guided therapeutic musculoskeletal injections. Skeletal Radiology, 2014, 43, 979-984.	1.2	4
14	Hip MRI: How Useful Is Intraarticular Contrast Material for Evaluating Surgically Proven Lesions of the Labrum and Articular Cartilage?. American Journal of Roentgenology, 2014, 202, 160-169.	1.0	138
15	Normative MR Cervical Spinal Canal Dimensions. Radiology, 2014, 271, 172-182.	3.6	73
16	Must we discontinue selective cervical nerve root blocks?. European Spine Journal, 2013, 22, 466-470.	1.0	28
17	Lumbar nerve root injections: a prospective cohort outcomes study comparing age- and gender-matched patients who returned an outcomes-based postal questionnaire with patients who did not return the postal questionnaire. Skeletal Radiology, 2013, 42, 1429-1435.	1.2	11
18	Magnetic resonance imaging frequently changes classification of acute traumatic thoracolumbar spine injuries. Skeletal Radiology, 2013, 42, 779-786.	1.2	56

#	Article	IF	CITATIONS
19	Human hand radiography using X-ray differential phase contrast combined with dark-field imaging. Skeletal Radiology, 2013, 42, 827-835.	1.2	39
20	C-arm flat-panel CT arthrography of the wrist and elbow: first experiences in human cadavers. Skeletal Radiology, 2013, 42, 419-429.	1.2	12
21	Change of editors. Skeletal Radiology, 2013, 42, 1-1.	1.2	1
22	Diagnostic performance of MRI measurements to assess hindfoot malalignment. An assessment of four measurement techniques. European Radiology, 2013, 23, 2594-2601.	2.3	20
23	A Systematic Review of Semiquantitative and Qualitative Radiologic Criteria for the Diagnosis of Lumbar Spinal Stenosis. American Journal of Roentgenology, 2013, 201, W735-W746.	1.0	76
24	Symptomatic Magnetic Resonance Imaging–Confirmed Lumbar Disk Herniation Patients: A Comparative Effectiveness Prospective Observational Study of 2 Age- and Sex-Matched Cohorts Treated With Either High-Velocity, Low-Amplitude Spinal Manipulative Therapy or Imaging-Guided Lumbar Nerve Root Injections. Journal of Manipulative and Physiological Therapeutics, 2013, 36, 218-225.	0.4	17
25	Diffusion tensor imaging of the median nerve at 3.0T using different MR scanners: Agreement of FA and ADC measurements. European Journal of Radiology, 2013, 82, e590-e596.	1.2	30
26	Imaging-Guided Subacromial Therapeutic Injections: Prospective Study Comparing Abnormalities on Conventional Radiography With Patient Outcomes. American Journal of Roentgenology, 2013, 201, 865-871.	1.0	12
27	Diagnostic Performance of Dual-Energy CT for the Detection of Traumatic Bone Marrow Lesions in the Ankle: Comparison with MR Imaging. Radiology, 2012, 264, 164-173.	3.6	127
28	Flat-Panel CT Arthrography. Investigative Radiology, 2012, 47, 312-318.	3.5	18
29	Imaging-guided lumbar facet injections: is there a difference in outcomes between low back pain patients who remember to return a postal questionnaire and those who do not?. Insights Into Imaging, 2012, 3, 411-418.	1.6	9
30	Are There Cervical Spine Findings at MR Imaging That Are Specific to Acute Symptomatic Whiplash Injury? A Prospective Controlled Study with Four Experienced Blinded Readers. Radiology, 2012, 262, 567-575.	3.6	61
31	Cervical muscle area measurements in whiplash patients: Acute, 3, and 6 months of followâ€up. Journal of Magnetic Resonance Imaging, 2012, 36, 1413-1420.	1.9	33
32	Radiologic Criteria for the Diagnosis of Spinal Stenosis: Results of a Delphi Survey. Radiology, 2012, 264, 174-179.	3.6	104
33	The posterolateral fluoroscopy-guided injection technique into the posterior subtalar joint: description of the procedure and pilot study on patient outcomes. Skeletal Radiology, 2012, 41, 699-705.	1.2	6
34	Computer assisted reconstruction of complex proximal humerus fractures for preoperative planning. Medical Image Analysis, 2012, 16, 704-720.	7.0	58
35	Manipulation of cortical gray matter oxygenation by hyperoxic respiratory challenge: field dependence of <i>R</i> <sub>2</sub> * and MR signal response. NMR in Biomedicine, 2012, 25, 1007-1014.	1.6	5
36	On the relevance of the Impact Factor and other factors. Skeletal Radiology, 2012, 41, 125-126.	1.2	4

#	Article	IF	CITATIONS
37	Degenerative Marrow (Modic) Changes on Cervical Spine Magnetic Resonance Imaging Scans. Spine, 2011, 36, 1081-1085.	1.0	51
38	Fluoroscopically Guided Diagnostic and Therapeutic Injections Into Foot Articulations: Report of Short-Term Patient Responses and Comparison of Outcomes Between Various Injection Sites. American Journal of Roentgenology, 2011, 197, 949-953.	1.0	16
39	Ultrasound for the evaluation of femoroacetabular impingement of the cam type. Diagnostic performance of qualitative criteria and alpha angle measurements. European Radiology, 2011, 21, 167-175.	2.3	46
40	Synovitis maps for the assessment of inflammatory diseases of the hand. European Radiology, 2011, 21, 1499-1508.	2.3	6
41	Adverse events from diagnostic and therapeutic joint injections: a literature review. Skeletal Radiology, 2011, 40, 5-12.	1.2	30
42	Skeletal Radiology turns 40. Skeletal Radiology, 2011, 40, 1131-1131.	1.2	0
43	CT-guided cervical nerve root injections: comparing the immediate post-injection anesthetic-related effects of the transforaminal injection with a new indirect technique. Skeletal Radiology, 2011, 40, 1603-1608.	1.2	24
44	In vitro and in vivo comparison of wrist MR imaging at 3.0 and 7.0 tesla using a gradient echo sequence and identical eightâ€channel coil array designs. Journal of Magnetic Resonance Imaging, 2011, 33, 661-667.	1.9	21
45	Cervical muscle area measurements in acute whiplash patients and controls. Journal of Magnetic Resonance Imaging, 2011, 33, 668-675.	1.9	12
46	MR imaging of the postoperative knee. Journal of Magnetic Resonance Imaging, 2011, 34, 1007-1021.	1.9	26
47	Alterations of the Transverse Ligament: An MRI Study Comparing Patients With Acute Whiplash and Matched Control Subjects. American Journal of Roentgenology, 2011, 197, 961-967.	1.0	18
48	Hindfoot Alignment Measurements: Rotation-Stability of Measurement Techniques on Hindfoot Alignment View and Long Axial View Radiographs. American Journal of Roentgenology, 2011, 197, 578-582.	1.0	86
49	Evidence-based radiology (part 1): Is there sufficient research to support the use of therapeutic injections for the spine and sacroiliac joints?. Skeletal Radiology, 2010, 39, 5-9.	1.2	32
50	Evidence-based radiology (part 2): Is there sufficient research to support the use of therapeutic injections into the peripheral joints?. Skeletal Radiology, 2010, 39, 11-18.	1.2	26
51	Articular cartilage and labral lesions of the glenohumeral joint: diagnostic performance of 3D water-excitation true FISP MR arthrography. Skeletal Radiology, 2010, 39, 473-480.	1.2	26
52	Radiological research activity 1998–2007: relationship to gross domestic product, health expenditure and public expenditure on education. Insights Into Imaging, 2010, 1, 269-280.	1.6	1
53	Assessment of structural lesions in sacroiliac joints enhances diagnostic utility of magnetic resonance imaging in early spondylarthritis. Arthritis Care and Research, 2010, 62, 1763-1771.	1.5	112
54	The diagnostic utility of magnetic resonance imaging in spondylarthritis: An international multicenter evaluation of one hundred eightyâ€seven subjects. Arthritis and Rheumatism, 2010, 62, 3048-3058.	6.7	261

#	Article	IF	CITATIONS
55	Magnetic resonance histologic correlation in rotator cuff tendons. Journal of Magnetic Resonance Imaging, 2010, 32, 165-172.	1.9	34
56	Assessment of active spinal inflammatory changes in patients with axial spondyloarthritis: validation of whole body MRI against conventional MRI. Annals of the Rheumatic Diseases, 2010, 69, 648-653.	0.5	41
57	Elbow Stiffness: Effectiveness of Conventional Radiography and CT to Explain Osseous Causes. American Journal of Roentgenology, 2010, 194, W515-W520.	1.0	33
58	CT-Guided Sternoclavicular Joint Injections: Description of the Procedure, Reliability of Imaging Diagnosis, and Short-Term Patient Responses. American Journal of Roentgenology, 2010, 195, W435-W439.	1.0	20
59	Do Patients with Structural Abnormalities of the Shoulder Experience Pain after MR Arthrography of the Shoulder?. Radiology, 2010, 256, 870-878.	3.6	8
60	Are Radiographic Trochanteric Surface Irregularities Associated with Abductor Tendon Abnormalities?. Radiology, 2010, 257, 754-763.	3.6	57
61	Ligaments and Plicae of the Elbow: Normal MR Imaging Variability in 60 Asymptomatic Subjects. Radiology, 2010, 257, 185-194.	3.6	83
62	Fatty Muscle Atrophy: Prevalence in the Hindfoot Muscles on MR Images of Asymptomatic Volunteers and Patients with Foot Pain. Radiology, 2009, 253, 160-166.	3.6	26
63	Degeneration of the Long Biceps Tendon: Comparison of MRI With Gross Anatomy and Histology. American Journal of Roentgenology, 2009, 193, 1367-1375.	1.0	49
64	Pain and Other Side Effects after MR Arthrography: Prospective Evaluation in 1085 Patients. Radiology, 2009, 250, 830-838.	3.6	89
65	Elbow Nerves: MR Findings in 60 Asymptomatic Subjects—Normal Anatomy, Variants, and Pitfalls. Radiology, 2009, 252, 148-156.	3.6	190
66	A morphological evaluation of botulinum neurotoxin A injections into the detrusor muscle using magnetic resonance imaging. World Journal of Urology, 2009, 27, 397-403.	1.2	58
67	Lactate and T 2 measurements of synovial aspirates at 1.5ÂT: differentiation of septic from non-septic arthritis. Skeletal Radiology, 2008, 37, 743-748.	1.2	6
68	Upregulation of αâ€ <b>s</b> keletal muscle actin and myosin heavy polypeptide gene products in degenerating rotator cuff muscles. Journal of Orthopaedic Research, 2008, 26, 1007-1011.	1.2	13
69	A computerized analysisâ€byâ€synthesis algorithm improves precision of linear wear measurements in total hip replacements. Journal of Orthopaedic Research, 2008, 26, 1121-1126.	1.2	1
70	Shoulder arthroplasty. European Radiology, 2008, 18, 2937-2948.	2.3	52
71	Intermethod agreement and interobserver correlation ofÂradiologic acromiohumeral distance measurements. Journal of Shoulder and Elbow Surgery, 2008, 17, 237-240.	1.2	87
72	MR Arthrography of Acetabular Cartilage Delamination in Femoroacetabular Cam Impingement <sup>1</sup> . Radiology, 2008, 249, 236-241.	3.6	148

#	Article	IF	CITATIONS
73	Internal Knee Derangement Assessed with 3-minute Three-dimensional Isovoxel True FISP MR Sequence: Preliminary Study. Radiology, 2008, 246, 526-535.	3.6	100
74	Fibrosis and Adventitious Bursae in Plantar Fat Pad of Forefoot: MR Imaging Findings in Asymptomatic Volunteers and MR Imaging–Histologic Comparison. Radiology, 2008, 246, 863-870.	3.6	49
75	MR Arthrography of the Hip: Differentiation between an Anterior Sublabral Recess as a Normal Variant and a Labral Tear. Radiology, 2008, 249, 947-954.	3.6	114
76	Direct MR Arthrography at 1.5 and 3.0 T: Signal Dependence on Gadolinium and Iodine Concentrations—Phantom Study. Radiology, 2008, 247, 706-716.	3.6	35
77	Abnormalities of the Lesser Tuberosity on Radiography and MRI: Association with Subscapularis Tendon Lesions. American Journal of Roentgenology, 2008, 191, 100-106.	1.0	41
78	Medial Collateral Ligament Complex of the Ankle: MR Appearance in Asymptomatic Subjects. Radiology, 2007, 242, 817-824.	3.6	91
79	Diagnosis of Articular Cartilage Abnormalities of the Knee: Prospective Clinical Evaluation of a 3D Water-Excitation True FISP Sequence. Radiology, 2007, 243, 475-482.	3.6	87
80	MR Arthrography of the Shoulder, Hip, and Wrist: Evaluation of Contrast Dynamics and Image Quality with Increasing Injection-to-Imaging Time. American Journal of Roentgenology, 2007, 188, 1081-1088.	1.0	48
81	Articular Cartilage Defects Detected with 3D Water-Excitation True FISP: Prospective Comparison with Sequences Commonly Used for Knee Imaging. Radiology, 2007, 245, 216-223.	3.6	92
82	Application of MRI of the wrist for age determination in international U-17 soccer competitions. British Journal of Sports Medicine, 2007, 41, 497-500.	3.1	110
83	The Clinical Consequences of Flexion Gap Asymmetry in Total Knee Arthroplasty. Journal of Arthroplasty, 2007, 22, 235-240.	1.5	119
84	Imaging findings predicting the outcome of cervical facet joint blocks. European Radiology, 2007, 17, 959-964.	2.3	32
85	Improved visualization of collateral ligaments of the ankle: multiplanar reconstructions based on standard 2D turbo spin-echo MR images. European Radiology, 2007, 17, 1162-1171.	2.3	14
86	MR arthrography in calcific tendinitis of the shoulder: diagnostic performance and pitfalls. European Radiology, 2007, 17, 1603-1610.	2.3	54
87	Hip pain in adults: MR imaging appearance of common causes. European Radiology, 2007, 17, 1746-1762.	2.3	11
88	Bone marrow changes on STIR MR images of asymptomatic feet and ankles. European Radiology, 2007, 17, 3066-3072.	2.3	22
89	MR imaging of the posterolateral corner of the knee. Skeletal Radiology, 2007, 36, 715-728.	1.2	73
90	Technical errors in MR arthrography. Skeletal Radiology, 2007, 37, 9-18.	1.2	49

#	Article	IF	CITATIONS
91	Notice of dual publication. Skeletal Radiology, 2007, 36, 905-905.	1.2	ο
92	Do MRI findings correlate with mobility tests? An explorative analysis of the test validity with regard to structure. European Spine Journal, 2007, 16, 803-812.	1.0	27
93	Symptomatology of recurrent low back pain in nursing and administrative professions. European Spine Journal, 2007, 16, 1789-1798.	1.0	17
94	Advances in musculoskeletal imaging and their clinical utility in the early diagnosis of spondyloarthritis. Current Rheumatology Reports, 2007, 9, 353-360.	2.1	10
95	Sympathetic Skin Response: Monitoring of CT-guided Lumbar Sympathetic Blocks. Radiology, 2006, 241, 595-602.	3.6	29
96	Magnetic Resonance Imaging of the Lumbar Spine. Spine, 2006, 31, 2701-2706.	1.0	48
97	Prospective evaluation of two different injection techniques for MR arthrography of the hip. European Radiology, 2006, 16, 473-478.	2.3	51
98	Magic angle effect in MR imaging of ankle tendons: influence of foot positioning on prevalence and site in asymptomatic subjects and cadaveric tendons. European Radiology, 2006, 16, 2197-2206.	2.3	50
99	Measuring orthopedic implant wear on standard radiographs with a precision in the 10μm-range. Medical Image Analysis, 2006, 10, 520-529.	7.0	5
100	Effect of aging and degeneration on disc volume and shape: A quantitative study in asymptomatic volunteers. Journal of Orthopaedic Research, 2006, 24, 1086-1094.	1.2	120
101	Therapeutic Efficacy of Facet Joint Blocks. American Journal of Roentgenology, 2006, 186, 1228-1233.	1.0	65
102	CT-Guided Core Biopsy of Subchondral Bone and Intervertebral Space in Suspected Spondylodiskitis. American Journal of Roentgenology, 2006, 186, 977-980.	1.0	92
103	Cartilaginous Defects of the Femorotibial Joint: Accuracy of Coronal Short Inversion Time Inversion-Recovery MR Sequence. Radiology, 2006, 240, 482-488.	3.6	46
104	MRI of Meniscal Lesions: Soft-Copy (PACS) and Hard-Copy Evaluation Versus Reviewer Experience. American Journal of Roentgenology, 2006, 186, 786-790.	1.0	10
105	Fat Content of Lumbar Paraspinal Muscles in Patients with Chronic Low Back Pain and in Asymptomatic Volunteers: Quantification with MR Spectroscopy. Radiology, 2006, 240, 786-792.	3.6	232
106	Diagnostic Performance of MR Arthrography After Rotator Cuff Repair. American Journal of Roentgenology, 2006, 186, 237-241.	1.0	53
107	Age determination by magnetic resonance imaging of the wrist in adolescent male football players. British Journal of Sports Medicine, 2006, 41, 45-52.	3.1	160
108	Swiss teleradiology survey: present situation and future trends. European Radiology, 2005, 15, 2157-2162.	2.3	15

#	Article	IF	CITATIONS
109	Imaging of Patellar Cartilage with a 2D Multiple-Echo Data Image Combination Sequence. American Journal of Roentgenology, 2005, 184, 1744-1748.	1.0	49
110	Abductor Tendons and Muscles Assessed at MR Imaging after Total Hip Arthroplasty in Asymptomatic and Symptomatic Patients. Radiology, 2005, 235, 969-976.	3.6	253
111	Primary Lymphoma of Bone: MRI and CT Characteristics During and After Successful Treatment. American Journal of Roentgenology, 2005, 184, 185-192.	1.0	49
112	Lumbar Disk Herniation: Do MR Imaging Findings Predict Recurrence after Surgical Diskectomy?. Radiology, 2005, 235, 562-567.	3.6	51
113	Clinical Course of Knees with Asymptomatic Meniscal Abnormalities: Findings at 2-year Follow-up after MR Imaging–based Diagnosis. Radiology, 2005, 237, 993-997.	3.6	11
114	Anterior Tibial Tendon Abnormalities: MR Imaging Findings. Radiology, 2005, 235, 977-984.	3.6	66
115	Spring Ligament Complex: MR Imaging–Anatomic Correlation and Findings in Asymptomatic Subjects. Radiology, 2005, 237, 242-249.	3.6	95
116	Fatty Atrophy of Supraspinatus and Infraspinatus Muscles: Accuracy of US. Radiology, 2005, 237, 584-589.	3.6	113
117	Submillimeter measurement of cup migration in clinical standard radiographs. IEEE Transactions on Medical Imaging, 2005, 24, 676-688.	5.4	28
118	<b>MR Arthrography of the Hip:</b> Diagnostic Performance of a Dedicated Water-Excitation 3D Double-Echo Steady-State Sequence to Detect Cartilage Lesions. American Journal of Roentgenology, 2004, 183, 1729-1735.	1.0	87
119	Cervical Nerve Root Blocks: Indications and Role of MR Imaging. Radiology, 2004, 233, 87-92.	3.6	49
120	Suspected Rotator Cuff Lesions: Tissue Harmonic Imaging versus Conventional US of the Shoulder. Radiology, 2004, 230, 243-249.	3.6	38
121	Arthrofibrosis Associated with Total Knee Arthroplasty:Gray-Scale and Power Doppler Sonographic Findings. American Journal of Roentgenology, 2004, 182, 337-340.	1.0	44
122	FDG PET for Differentiation of Infection and Aseptic Loosening in Total Hip Replacements: Comparison with Conventional Radiography and Three-Phase Bone Scintigraphy. Radiology, 2004, 231, 333-341.	3.6	183
123	Frozen Shoulder: MR Arthrographic Findings. Radiology, 2004, 233, 486-492.	3.6	271
124	Assessment of Fat Content in Supraspinatus Muscle with Proton MR Spectroscopy in Asymptomatic Volunteers and Patients with Supraspinatus Tendon Lesions. Radiology, 2004, 232, 709-715.	3.6	82
125	MR Image–based Grading of Lumbar Nerve Root Compromise due to Disk Herniation: Reliability Study with Surgical Correlation. Radiology, 2004, 230, 583-588.	3.6	208
126	Cartilage Lesions in the Hip: Diagnostic Effectiveness of MR Arthrography. Radiology, 2003, 226, 382-386.	3.6	297

#	Article	IF	CITATIONS
127	MRI Features of the Acromioclavicular Joint That Predict Pain Relief from Intraarticular Injection. American Journal of Roentgenology, 2003, 181, 755-760.	1.0	62
128	Prevalence and Size of Meniscal Cysts, Ganglionic Cysts, Synovial Cysts of the Popliteal Space, Fluid-Filled Bursae, and Other Fluid Collections in Asymptomatic Knees on MR Imaging. American Journal of Roentgenology, 2003, 180, 1431-1436.	1.0	93
129	Achilles Tendons: Clinical Relevance of Neovascularization Diagnosed with Power Doppler US. Radiology, 2003, 227, 556-560.	3.6	234
130	Articular Cartilage Lesions of the Glenohumeral Joint: Diagnostic Effectiveness of MR Arthrography and Prevalence in Patients with Subacromial Impingement Syndrome. Radiology, 2003, 226, 165-170.	3.6	114
131	Midterm Outcome after Vertebroplasty: Predictive Value of Technical and Patient-related Factors. Radiology, 2003, 227, 662-668.	3.6	161
132	CT Arthrography of the Glenohumeral Joint: CT Fluoroscopy Versus Conventional CT and Fluoroscopy—Comparison of Image-Guidance Techniques. Radiology, 2003, 229, 153-158.	3.6	29
133	<b>Patients with Suspected Meniscal Tears:</b> Prevalence of Abnormalities Seen on MRI of 100 Symptomatic and 100 Contralateral Asymptomatic Knees. American Journal of Roentgenology, 2003, 181, 635-641.	1.0	150
134	Morton Neuroma: MR Imaging in Prone, Supine, and Upright Weight-bearing Body Positions. Radiology, 2003, 226, 849-856.	3.6	80
135	FDG Positron Emission Tomography for Differentiation of Degenerative and Infectious Endplate Abnormalities in the Lumbar Spine Detected on MR Imaging. American Journal of Roentgenology, 2002, 179, 1151-1157.	1.0	174
136	Clinical Outcome of Edema-like Bone Marrow Abnormalities of the Foot. Radiology, 2002, 222, 184-188.	3.6	71
137	Bone Marrow Abnormalities of Foot and Ankle: STIR versus T1-weighted Contrast-enhanced Fat-suppressed Spin-Echo MR Imaging. Radiology, 2002, 224, 463-469.	3.6	97
138	Is Impingement the Cause of Jumper's Knee?. American Journal of Sports Medicine, 2002, 30, 388-395.	1.9	81
139	Evaluation of Complex Joint Motion With Computer-Based Analysis of Fluoroscopic Sequences. Investigative Radiology, 2002, 37, 73-76.	3.5	11
140	Young Investigator Award 2001 Winner: Risk Factors for Lumbar Disc Degeneration. Spine, 2002, 27, 125-134.	1.0	213
141	Persistent paraplegia after an aqueous 7.5% phenol solution to the anterior motor root for intercostal neurolysis: A case report. Archives of Physical Medicine and Rehabilitation, 2002, 83, 283-285.	0.5	31
142	Osteoid osteoma of the capitate. Arthritis and Rheumatism, 2002, 46, 2808-2810.	6.7	13
143	Reply to A. Karantanas: MR arthrographic variability of the arthroscopically normal glenoid labrum: qualitative and quantitative assessment. European Radiology, 2002, 12, 492-492.	2.3	0
144	Laser-induced thermotherapy of the vertebral body: preliminary assessment of safety and real-time magnetic resonance monitoring in an animal model. Investigative Radiology, 2002, 37, 557-61.	3.5	2

#	Article	IF	CITATIONS
145	Magnetic Resonance Classification of Lumbar Intervertebral Disc Degeneration. Spine, 2001, 26, 1873-1878.	1.0	2,985
146	Can MR Measurement of Renal Artery Flow and Renal Volume Predict the Outcome of Percutaneous Transluminal Renal Angioplasty?. CardioVascular and Interventional Radiology, 2001, 24, 233-239.	0.9	54
147	CT-Assisted Percutaneous Removal of an Osteoid Osteoma. Orthopedics and Traumatology, 2001, 9, 159-165.	0.0	Ο
148	MR arthrographic variability of the arthroscopically normal glenoid labrum: qualitative and quantitative assessment. European Radiology, 2001, 11, 559-566.	2.3	45
149	Patient's Assessment of Discomfort during MR Arthrography of the Shoulder. Radiology, 2001, 221, 775-778.	3.6	50
150	Painful Lumbar Disk Derangement: Relevance of Endplate Abnormalities at MR Imaging. Radiology, 2001, 218, 420-427.	3.6	300
151	Palmar Tilt of the Distal Radius: Influence of Off-lateral Projection— Initial Observations. Radiology, 2001, 220, 594-600.	3.6	27
152	Selective Nerve Root Blocks for the Treatment of Sciatica: Evaluation of Injection Site and Effectiveness—A Study with Patients and Cadavers. Radiology, 2001, 221, 704-711.	3.6	155
153	MR Arthrography of the Glenohumeral Joint: Two Concentrations of Gadoteridol versus Ringer Solution as the Intraarticular Contrast Material. Radiology, 2001, 220, 219-224.	3.6	43
154	MR Morphology of Alar Ligaments and Occipitoatlantoaxial Joints: Study in 50 Asymptomatic Subjects. Radiology, 2001, 218, 133-137.	3.6	122
155	Natural History of Individuals With Asymptomatic Disc Abnormalities in Magnetic Resonance Imaging. Spine, 2000, 25, 1484-1492.	1.0	187
156	MR imaging after rotator cuff repair: full-thickness defects and bursitis-like subacromial abnormalities in asymptomatic subjects. Skeletal Radiology, 2000, 29, 314-319.	1.2	105
157	Dynamic MR Imaging of the Hip in Legg-Calvé-Perthes Disease. American Journal of Roentgenology, 2000, 174, 1635-1637.	1.0	23
158	Characteristics of Triangular Fibrocartilage Defects in Symptomatic and Contralateral Asymptomatic Wrists. Radiology, 2000, 216, 840-845.	3.6	78
159	Positional MR Imaging of the Lumbar Spine: Does It Demonstrate Nerve Root Compromise Not Visible at Conventional MR Imaging?. Radiology, 2000, 215, 247-253.	3.6	158
160	Bone Marrow Edema Pattern in Osteoarthritic Knees: Correlation between MR Imaging and Histologic Findings. Radiology, 2000, 215, 835-840.	3.6	581
161	Femoral Trochlear Dysplasia: MR Findings. Radiology, 2000, 216, 858-864.	3.6	308
162	Imaging of degenerative and posttraumatic disease in the shoulder joint with ultrasound. European Journal of Radiology, 2000, 35, 119-125.	1.2	38

#	Article	IF	CITATIONS
163	Morton Neuroma: Effect of MR Imaging Findings on Diagnostic Thinking and Therapeutic Decisions. Radiology, 1999, 213, 583-588.	3.6	89
164	Subscapularis Tendon Tears: Detection and Grading at MR Arthrography. Radiology, 1999, 213, 709-714.	3.6	220
165	Posteromedial corner of the knee: MR imaging with gross anatomic correlation. Skeletal Radiology, 1999, 28, 305-311.	1.2	76
166	Real-time MR-guided joint puncture and arthrography: preliminary results. European Radiology, 1999, 9, 201-204.	2.3	30
167	Virtual MR arthroscopy: New insights into joint morphology. Journal of Magnetic Resonance Imaging, 1999, 9, 757-760.	1.9	11
168	Fatty degeneration of the muscles of the rotator cuff: Assessment by computed tomography versus magnetic resonance imaging. Journal of Shoulder and Elbow Surgery, 1999, 8, 599-605.	1.2	1,184
169	Lesions of the Reflection Pulley of the Long Biceps Tendon. Investigative Radiology, 1999, 34, 463.	3.5	81
170	6 What help and what confusion can imaging provide?. Bailliere's Clinical Rheumatology, 1998, 12, 115-139.	1.0	10
171	MRI of the foot and ankle: Diagnostic performance and patient acceptance of a dedicated low field MR scanner. Journal of Magnetic Resonance Imaging, 1998, 8, 711-716.	1.9	22
172	MRI of patellar articular cartilage: Evaluation of an optimized gradient-echo sequence (3D-DESS). Journal of Magnetic Resonance Imaging, 1998, 8, 1246-1251.	1.9	82
173	Magnetic Resonance Imaging of the Forearm. Investigative Radiology, 1998, 33, 6-11.	3.5	3
174	Quantitative Assessment of the Muscles of the Rotator Cuff with Magnetic Resonance Imaging. Investigative Radiology, 1998, 33, 163-170.	3.5	421
175	MRI of the Common Peroneal Nerve. Journal of Computer Assisted Tomography, 1998, 22, 925-931.	0.5	37
176	Hemophilic pseudotumor: spectrum of MR findings. Skeletal Radiology, 1997, 26, 468-474.	1.2	59
177	Dynamic MR imaging of carpal tunnel syndrome. Skeletal Radiology, 1997, 26, 482-487.	1.2	39
178	Triangular fibrocartilage and intercarpal ligaments of the wrist: Does MR arthrography improve standard MRI?. Journal of Magnetic Resonance Imaging, 1997, 7, 590-594.	1.9	110
179	MR Arthrography of the Elbow: Normal Anatomy and Diagnostic Pitfalls. Journal of Computer Assisted Tomography, 1997, 21, 516-522.	0.5	36
180	Fast Spin-Echo Inversion-Recovery Imaging versus Fast T2- Weighted Spin-Echo Imaging in Bone Marrow Abnormalities. Investigative Radiology, 1995, 30, 110-114.	3.5	48

#	Article	IF	CITATIONS
181	Knee Joint Hyaline Cartilage Defects. Journal of Computer Assisted Tomography, 1992, 16, 597-603.	0.5	66
182	Inexpensive Technique for Performing Magnetic Resonance-Pathologic Correlation in Cadavers. Investigative Radiology, 1992, 27, 323-325.	3.5	28
183	Bone excrescence at the medial base of the distal phalanx of the first toe: normal variant, reactive change, or neoplasia?. Skeletal Radiology, 1992, 21, 161-5.	1.2	7
184	Gadolinium-DOTA Enhanced MR Imaging of Adnexal Tumors. Journal of Computer Assisted Tomography, 1990, 14, 939-949.	0.5	40