Anandh G Rajamohan

List of Publications by Year in descending order

Source: https://exaly.com/author-pdf/1709920/publications.pdf Version: 2024-02-01

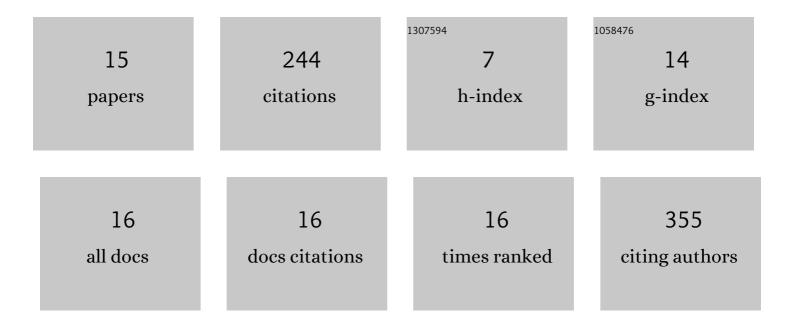

#	Article	lF	CITATIONS
1	A Comparison of WebRTC and Conventional Videoconferencing for Synchronized Remote Medical Image Presentation. Journal of Digital Imaging, 2022, 35, 68-76.	2.9	2
2	Changes in Social Media Impact of the Radiological Literature During the Covid-19 Pandemic. Academic Radiology, 2021, 28, 151-157.	2.5	5
3	Chronic tophaceous gout causing lumbar spinal stenosis. Radiology Case Reports, 2021, 16, 237-240.	0.6	3
4	Imaging of the post-operative orbit and associated complications. Journal of Clinical Neuroscience, 2021, 89, 437-447.	1.5	0
5	Virtual Read-Out: Radiology Education for the 21st Century During the COVID-19 Pandemic. Academic Radiology, 2020, 27, 872-881.	2.5	67
6	Caught in the act: Allergic-like reaction to gadolinium-based contrast agent in POEMS syndrome. Radiology Case Reports, 2020, 15, 887-890.	0.6	1
7	Posterior Reversible Encephalopathy Syndrome (PRES): Pathophysiology and Neuro-Imaging. Frontiers in Neurology, 2020, 11, 463.	2.4	60
8	Advanced Imaging Techniques in Diagnosis of Posterior Reversible Encephalopathy Syndrome (PRES). Frontiers in Neurology, 2020, 11, 165.	2.4	17
9	Common Data Elements in Head and Neck Radiology Reporting. Neuroimaging Clinics of North America, 2020, 30, 379-391.	1.0	4
10	Traumatic Neck and Skull Base Injuries. Radiographics, 2019, 39, 1796-1807.	3.3	13
11	ls It or Is It Not? Brain Tumor Mimics. Seminars in Roentgenology, 2018, 53, 62-76.	0.6	4
12	CT Angiography of the Head in Extracorporeal Membrane Oxygenation. American Journal of Neuroradiology, 2017, 38, 773-776.	2.4	16
13	Treatment of multifocal central nervous system AIDS-related Epstein Barr virus-associated malignant myopericytoma with bevacizumab. Radiology of Infectious Diseases, 2017, 4, 121-127.	0.0	4
14	Imaging of the Sella and Parasellar Region. Radiologic Clinics of North America, 2017, 55, 83-101.	1.8	39
15	Concurrent Intracranial and Spinal Subdural Hematoma in a Teenage Athlete: A Case Report of This Rare Entity, Case Reports in Radiology, 2014, 2014, 1-5	0.3	9